CASE REPORT

Maxillofacial Plastic and Reconstructive Surgery a SpringerOpen Journal

Open Access

Bimaxillary orthognathic surgery and condylectomy for mandibular condyle osteochondroma: a case report

Young-Wook Park^{1*}, Woo-Young Lee¹, Kwang-Jun Kwon¹, Seong-Gon Kim¹ and Suk-Keun Lee²

Abstract

Osteochondroma is rarely reported in the maxillofacial region; however, it is prevalent in the mandibular condyle. This slowly growing tumor may lead to malocclusion and facial asymmetry. A 39-year-old woman complained of gradual development of anterior and posterior unilateral crossbite, which resulted in facial asymmetry. A radiological study disclosed a large tumor mass on the top of the left mandibular condyle. This bony tumor was surgically removed through condylectomy and the remaining condyle head was secured. Subsequently, bimaxillary orthognathic surgery was performed to correct facial asymmetry and malocclusion. Pathological diagnosis was osteochondroma; immunohistochemistry showed that the tumor exhibited a conspicuous expression of BMP-4 and BMP-2 but rarely expression of PCNA. There was no recurrence at least for 1 year after the operation. Patient's functional and esthetic rehabilitation was uneventful.

Keywords: Osteochondroma; Condylectomy; Bimaxillary orthognathic surgery; BMP-4 expression

Background

Osteochondroma is one of the most common benign bone tumors (~40% of all benign tumors; 10% of all primary bone tumors) [1]. It usually occurs in the femur or tibia [2]. However, this tumor is rarely found in the maxillofacial region. The condyle and coronoid process of the mandible are the most prevalent sites of osteochondroma occurrence; however, relatively high incidence was also reported in the mandibular condyle [3].

Many options can be considered for the treatment of osteochondroma, including resection via local excision (condylectomy), arthroplasty, and vertical ramus osteotomy. Reconstruction with an autogenous bone graft such as costochondral graft or total joint replacement with a Temporomandibular joint prosthesis can also be good treatment options [1].

If the patient has malocclusion, two-step approaches, such as resection followed by orthognathic surgery have been used. However, there are few reports of mass resection

* Correspondence: ywpark@gwnu.ac.kr

¹Department of Oral and Maxillofacial Surgery, College of Dentistry, Gangneung-Wonju National University, 7 jukheon-gil, Gangneung 210-702, Gangwondo, Republic of Korea

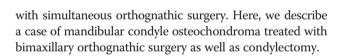

Case presentation

A 39-year-old woman was referred for facial asymmetry and malocclusion, which had slowly progressed over 4 years. She visited a dental hospital 2 years before admission and was diagnosed with chondroma by radiological observation. She did not experience any systemic diseases or accidental trauma. Although she had been treated for malocclusion in a local clinic, her malocclusion was not appropriately corrected but gradually worsened. Written informed consent was obtained from the patient for the publication of this report and any accompanying images.

Clinical examination revealed severe malocclusion and facial asymmetry. Intraorally, her midline of the mandibular teeth was deviated to the right side by up to 12 mm (Figures 1; A, B). She showed severe anterior crossbite and posterior crossbite on the right side, and an Angle Class III molar key on the left side and Class II molar key on the right side. She also complained of slight pain in her left TMJ during mouth opening. Her mouth opening was greatly shifted to the right side and was up to 35 mm.



© 2015 Park et al.; licensee Springer. This is an Open Access article distributed under the terms of the Creative Commons Attribution License (http://creativecommons.org/licenses/by/4.0), which permits unrestricted use, distribution, and reproduction in any medium, provided the original work is properly credited.

Full list of author information is available at the end of the article

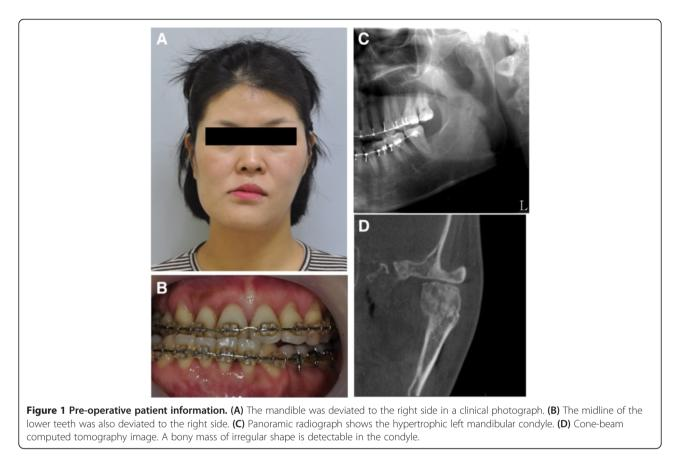

Panoramic view revealed an irregular articular surface of the left mandibular condyle and a large bony mass $(18 \times 20 \times 22 \text{ mm})$, which was diagnosed as probable osteochondroma. In cone-beam computed tomography (CBCT), bone marrow and a bony trabecular pattern were observed (Figures 1; C, D). A bone scan image showed a hot spot on the left mandibular condyle. Based on clinical and radiographic examination, the lesion of the left mandibular condyle was considered as osteochondroma.

Since the patient's chief complains were facial asymmetry and malocclusion, condylectomy on the left condyle with simultaneous bimaxillary orthognathic surgery was planned. Because of the tumor growth, the patient's maxillary dental arch was canted right and up by 3 mm in cephalometric analysis. Under general anesthesia, Le Fort I osteotomy was performed to correct maxillary canting. Sagittal split ramus osteotomy was also performed on the right side of the mandible and vertical ramus osteotomy was performed on the left side by a submandibular approach. After taking out a condylar segment, the irregularly out-growing tumor was removed along with a portion of normal tissue and condylectomy was also performed. To level both TMJs, a 5-mm fragment of cortical bone was harvested from the exposed mandibular angle area and grafted below the osteotomized segment (Figure 2). Then, the segment was reinserted into the condylar fossa. The distal segment of the mandible was positioned as guided by the final splint, and both sides of the mandible were fixed with an absorbable mesh and screws (Osteotrans-MX[°]; Takiron, Osaka, Japan).

On histological examination, a chondroid mass was found on the capsule of the mandibular condyle, which was extended into underlying trabecular bones. The chondroid tissue showed many hyperplastic chondrocytes, which were mostly surrounded by hyalinized matrix and subsequently underwent ossification to produce trabecular bones. The underlying trabecular bones were irregular in shape and anastomosed each other, resulting in cancellous bone with abundant marrow stromal tissue (Figures 3; A1, A2). On immunohistochemical staining, the chondroid tissue was conspicuously positive for BMP-4 (bone morphogenetic protein-4; antibody was from Santa Cruz Biotechnology, Santa Cruz, CA, USA) (Figures 3; B1, B2) and the trabecular bones were slightly positive for BMP-2 (bone morphogenetic protein-2; antibody was from Santa Cruz Biotechnology) (Figure 3; C). This tumor was finally diagnosed as osteochondroma, and the entire tumor tissue examined was rarely positive for PCNA (proliferating cell nuclear antigen; antibody was from DAKO, Glostrup, Denmark) (Figure 3; D).

The post-operative course was uneventful. Intermaxillary fixation was performed to stabilize the jaws for 2 weeks.

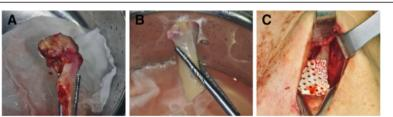

Figure 2 Operation photographs. (A) A condyle segment was taken out of the fossa. (B) Extraorally, high condylectomy was performed. (C) The segment was fixed via an absorbable mesh and screws.

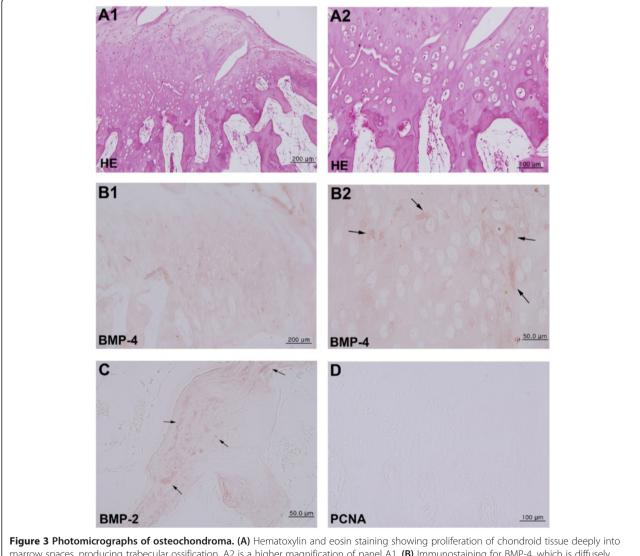

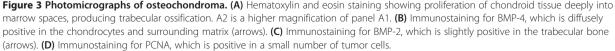

The patient performed jaw movement exercises for 3 months after removal of intermaxillary fixation. At 12 months post-operation, the range of maximum mouth opening was 40 mm without pain or any interference, and no signs of recurrence were observed (Figures 4, 5).

Discussion

Osteochondroma is a benign tumor of bone and cartilage. It is common in axial skeleton bones such as femur or tibia, but rare in the maxillofacial region [4]. In the mandibular condyle, osteochondroma may co-occur with chondroma and osteoma [3]. It occurs slightly more often in females than in males (1.22:1) [5]. Clinical manifestations of osteochondroma of the mandibular condyle are facial asymmetry, malocclusion, and joint pain [6]. Seki et al. reported a case of an osteochondroma patient with complete hearing loss [7]. Initially osteochondroma usually presents no symptoms, but symptoms may develop as the tumor size increases. The tumor may impinge on adjacent anatomic structures, such as nerves and bones [8]. Usually, slowly growing osteochondroma causes gradual vertical elongation of the affected side [6], but

sometimes patients cannot recognize pathologic changes of their jaws. Our patient had facial asymmetry with chin deviation to the right side, severe malocclusion with crossbite and left TMJ pain.

A genetic component may be involved in this disease [9]. Another factor that increases the risk of osteochondroma is trauma [10]. However, the etiology of this disease is not clear. Our patient stated that she had no history of trauma to the left TMJ area and no systemic diseases.

Some patients exhibit vertical elongation of the affected side and slight pain [5]. Panoramic view and computed tomography (CT) can be valuable tools to diagnose this tumor. In panoramic view, osteochondroma can be detectable as an exophytic mass with mixed density and sclerosed appearance [1]. CT is more useful than panoramic view to visualize the mass and the relationships among adjacent anatomic structures [6].

Facial asymmetry and malocclusion may also be observed in condylar hyperplasia and other differential diagnoses such as osteoma, chondroma, fibrous dysplasia, fibrosarcoma, and chondrosarcoma [11]. Thus, histopathological diagnosis is important. Histopathologically, osteochondroma represents bone proliferation with a hyaline

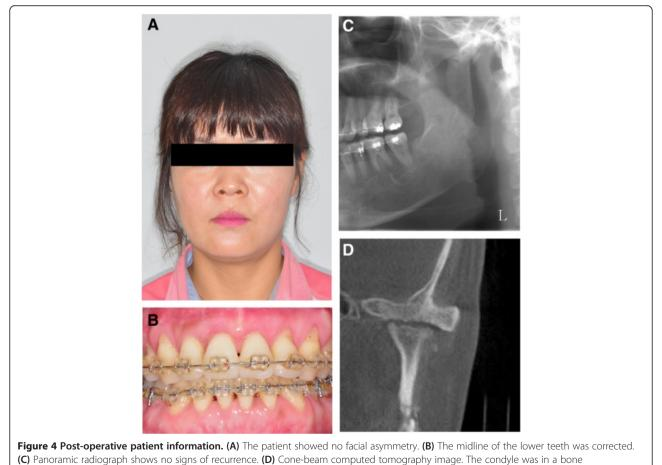

remodeling state.

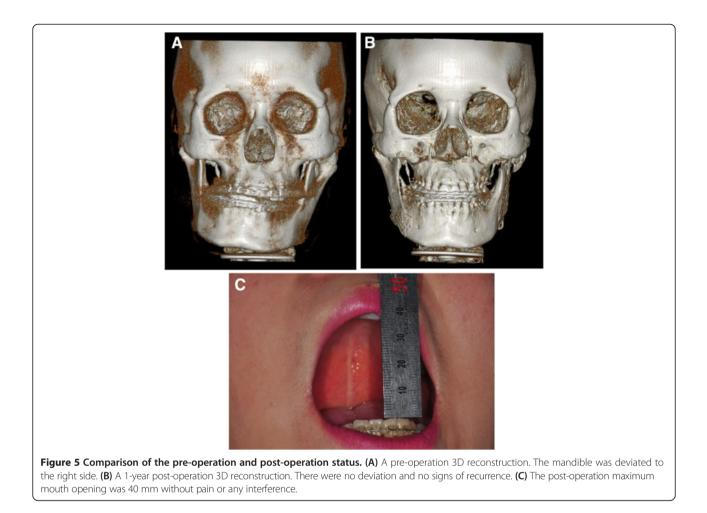

cartilage–capped osseous growth [2,3]. In contrast to other bone tumors, chondrocytes of osteochondroma show intracytoplasmic eosinophilic inclusions or hyaline globules inside them [2].

On histological observation, the present osteochondroma showed diffuse proliferation of chondroid tissue, which partly produced ossifying trabecular bones. The chondroid tissue was conspicuously positive for BMP-4 and the trabecular bones were slightly positive for BMP-2. Most chondrocytes were surrounded by hyalinized chondroid material and showed rare PCNA immunoreaction. Therefore, we presume that the present tumor was derived from condyle chondrocytes that showed ossification, and are confident in the osteochondroma diagnosis. We also believe that the present osteochondroma was a relatively well-differentiated benign tumor with low proliferative potential.

The protocol for treatment of osteochondroma of the mandibular condyle is controversial. If only the head of the condyle is involved without tumor extension into the neck, local resection or conservative condylectomy with contouring the affected condylar head can be the appropriate choice [1]. However, conservative approach may result in recurrence of the lesion or malignant changes [5]. In case of osteochondroma requiring the removal of the condylar head and neck, total condylectomy with joint reconstruction is recommended [12]. Costochondral or sternoclavicular grafts are considered for the reconstruction of the condyle, but in this case donor site morbidity and bone resorption are possible [13]. Alloplastic TMJ replacement may be performed, but it may lead to infection and heterotopic bone formation [14]. We performed high condylectomy to remove the mass. For 12 months after surgery, the patient had not complained of any discomfort and we could not find any signs of recurrence or malignant changes.

Deviation of the mandible because of osteochondroma of the mandibular condyle can also change the occlusion plane. In this case, orthognathic surgery should be considered. It can re-establish optimal occlusion and improve facial aesthetics [3]. There are many benefits of simultaneous TMJ and orthognathic surgery. First, only one operation under general anesthesia is required. Second, the surgeon can balance the occlusion, TMJs, jaws, and neuromuscular structure at the same time. It also reduces the overall treatment time [15]. In our case, the patient showed canting of the occlusion plane right and up by 3 mm. Because the chief complaints of the patient were facial asymmetry and malocclusion, we used both Le Fort I osteotomy and mandibular set-back surgery with removal of osteochondroma via condylectomy. It was possible that a small portion of the osteochondroma lesion still remained in the mandibular condyle. However, the patient's mandibular condyle healed uneventfully and functioned well with no evidence of recurrence. Therefore, condylectomy performed in this study seemed to be appropriate. Although we are planning to perform additional follow-up checks, we presume that condylectomy with bimaxillary orthognathic surgery was effective in this patient. At 12 months post-operation, the patient was satisfied with the outcome.

Conclusion

Osteochondromas of the mandibular condyle can represent facial asymmetry, malocclusion, and TMJ pain. It can also occur occlusion plane disharmony between maxilla and mandible. Bimaxillary orthognathic surgery is able to improve the occlusion status as well as the esthetic facial profile, simultaneously. The condylectomy with orthognathic surgery can be good choice to treat osteochondroma of mandibular condyle in facial deformity patients.

Competing interests

The authors declare that they have no competing interests.

Authors' contributions

YWP was the operator of this case. WYL was the assistant of this surgery and first author, drafted the manuscript. KJK was the anesthetist, participated in general anesthesia of this case. SGK was participated in the manuscript corrected. SKL was the pathologist and carried out histopathologic analysis. All authors read and approved the final manuscript.

Acknowledgements

This study was supported by a grant from the Next-Generation BioGreen21 Program (Center for Nutraceutical & Pharmaceutical Materials no. PJ009013), Rural Development Administration, Republic of Korea.

Author details

¹Department of Oral and Maxillofacial Surgery, College of Dentistry, Gangneung-Wonju National University, 7 jukheon-gil, Gangneung 210-702, Gangwondo, Republic of Korea. ²Department of Oral Pathology, College of Dentistry, Gangneung-Wonju National University, Gangneung, Korea.

Received: 11 January 2015 Accepted: 12 January 2015 Published online: 05 February 2015

References

- Morey-Mas MA, Caubet-Biayna J, Iriarte-Ortabe JI (2011) Osteochondroma of the temporomandibular joint treated by means of condylectomy and immediate reconstruction with a total stock prosthesis. J Oral Maxillofac Res 1:e4
- Roychoudhury A, Bhatt K, Yadav R, Bhutia O, Roychoudhury S (2011) Review of osteochondroma of mandibular condyle and report of a case series. J Oral Maxillofac Surg 69:2815–2823
- González-Otero S, Navarro-Cuéllar C, Escrig-de Teigeiro M, Fernández-Alba-Luengo J, Navarro-Vila C (2009) Osteochondroma of the mandibular

condyle: resection and reconstruction using vertical sliding osteotomy of the mandibular ramus. Med Oral Patol Oral Cir Bucal 14:E194–E197

- Stringer DE, Chatelain KB, Tandon R (2013) Surgical treatment of jacob's disease: a case report involving an osteochondroma of the coronoid process. Case Rep Surg 2013:253740
- Ramos-Murguialday M, Morey-Mas MÁ, Janeiro-Barrera S, García-Sánchez A, Molina-Barraguer I, Iriarte-Ortabe JI (2012) Osteochondroma of the temporomandibular joint: report of 2 cases emphasizing the importance of personalizing the surgical treatment. Oral Surg Oral Med Oral Pathol Oral Radiol 113:e41–e47
- Utumi ER, Pedron IG, Perrella A, Zambon CE, Ceccheti MM, Cavalcanti MGP (2010) Osteochondroma of the temporomandibular joint: a case report. Braz Dent J 21:253–258
- 7. Seki H, Fukuda M, Takahashi T, lino M (2003) Condylar osteochondroma with complete hearing loss: report of a case. J Oral Maxillofac Surg 61:131–133
- Nanda Kishore D, Shiva Kumar H, Umashankara K, Rai KK (2013) Osteochondroma of the mandible: a rare case report. Case Rep Pathol 2013:167862
- 9. Porter D, Simpson A (1999) The neoplastic pathogenesis of solitary and multiple osteochondromas. J Pathol 188:119–125
- Ortakoglu K, Akcam T, Sencimen M, Karakoc O, Ozyigit HA, Bengi O (2007) Osteochondroma of the mandible causing severe facial asymmetry: a case report. Oral Surg Oral Med Oral Pathol Oral Radiol Endod 103:e21–e28
- Santos GS, Gomes JB, de Sousa MS et al (2014) Using conservative condylectomy for management of a large osteochondroma of the mandibular condyle with 6-year follow-up. J Craniofac Surg 25:e102–e104
- Wolford LM, Mehra P, Franco P (2002) Use of conservative condylectomy for treatment of osteochondroma of the mandibular condyle. J Oral Maxillofac Surg 60:262–268
- Saeed N, Kent J (2003) A retrospective study of the costochondral graft in TMJ reconstruction. Int J Oral Maxillofac Surg 32:606–609
- 14. Mercuri L (2012) Alloplastic temporomandibular joint replacement: rationale for the use of custom devices. Int J Oral Maxillofac Surg 41:1033–1040
- 15. Wolford LM (2007) Clinical indications for simultaneous TMJ and orthognathic surgery. Cranio 25:273–282

Submit your manuscript to a SpringerOpen[®] journal and benefit from:

- Convenient online submission
- Rigorous peer review
- Immediate publication on acceptance
- Open access: articles freely available online
- ► High visibility within the field
- Retaining the copyright to your article

Submit your next manuscript at > springeropen.com